Labial aspect of upper central incisor



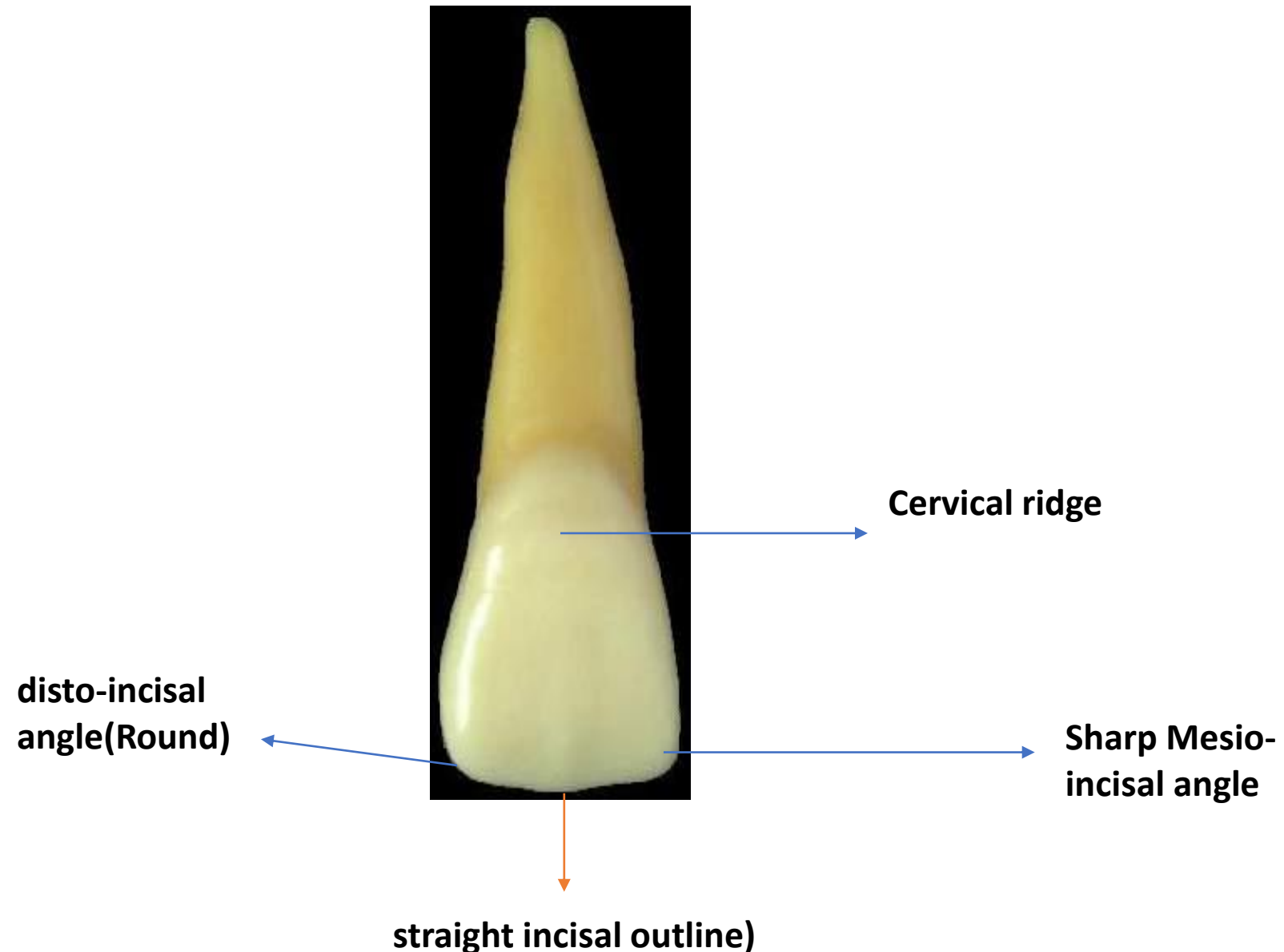

Lingual aspect of upper central incisor



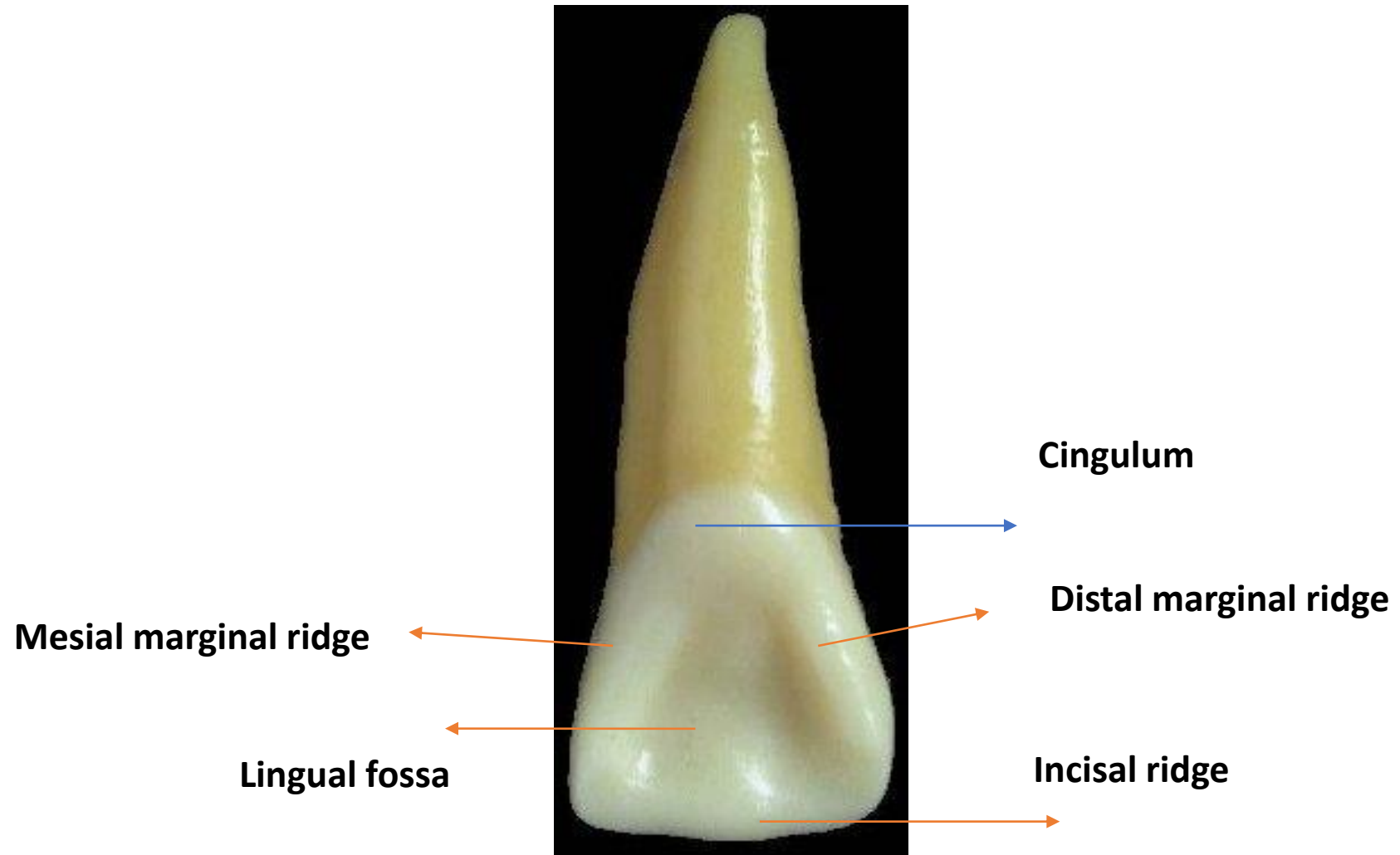

Incisal aspect of upper central incisor



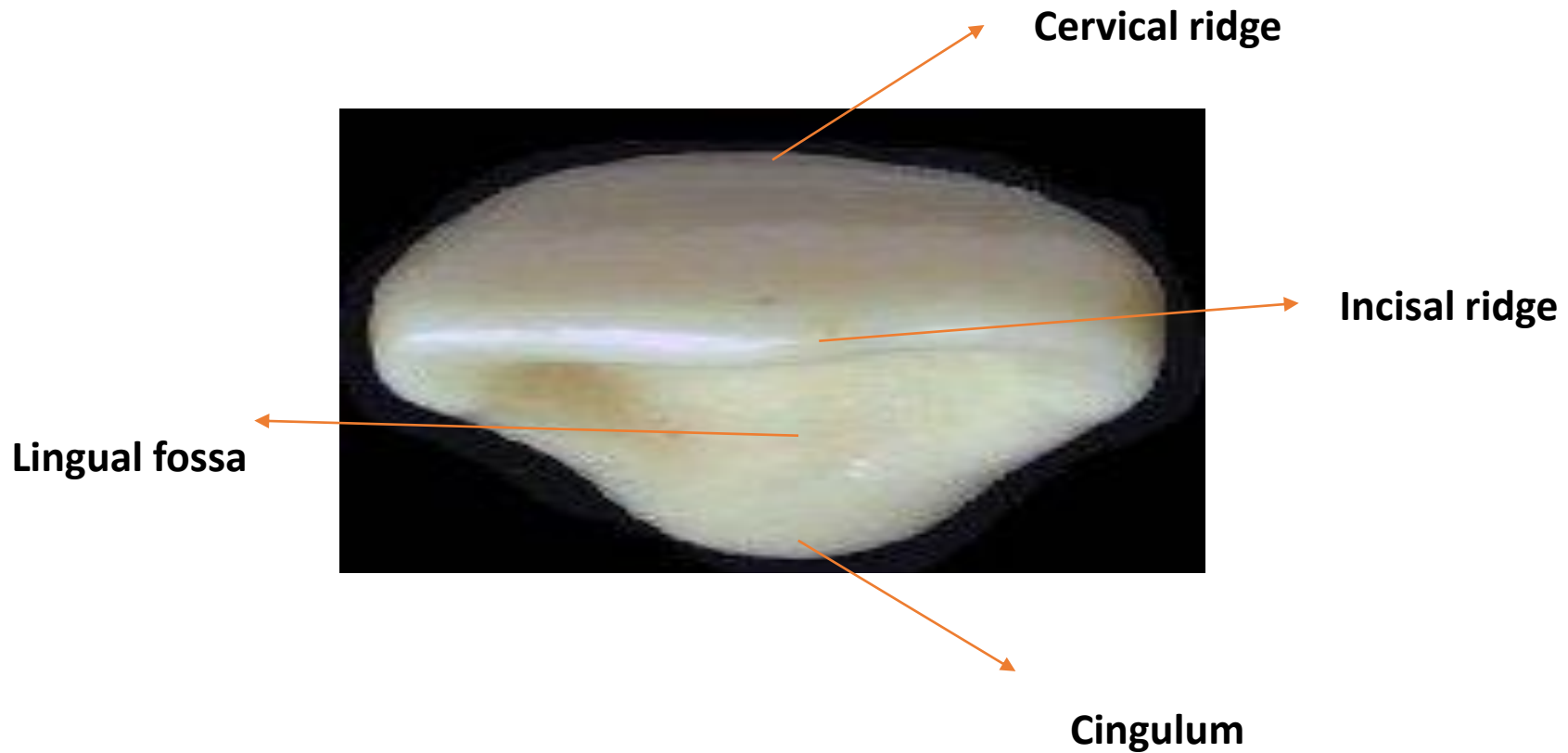

Labial aspect of upper lateral incisor



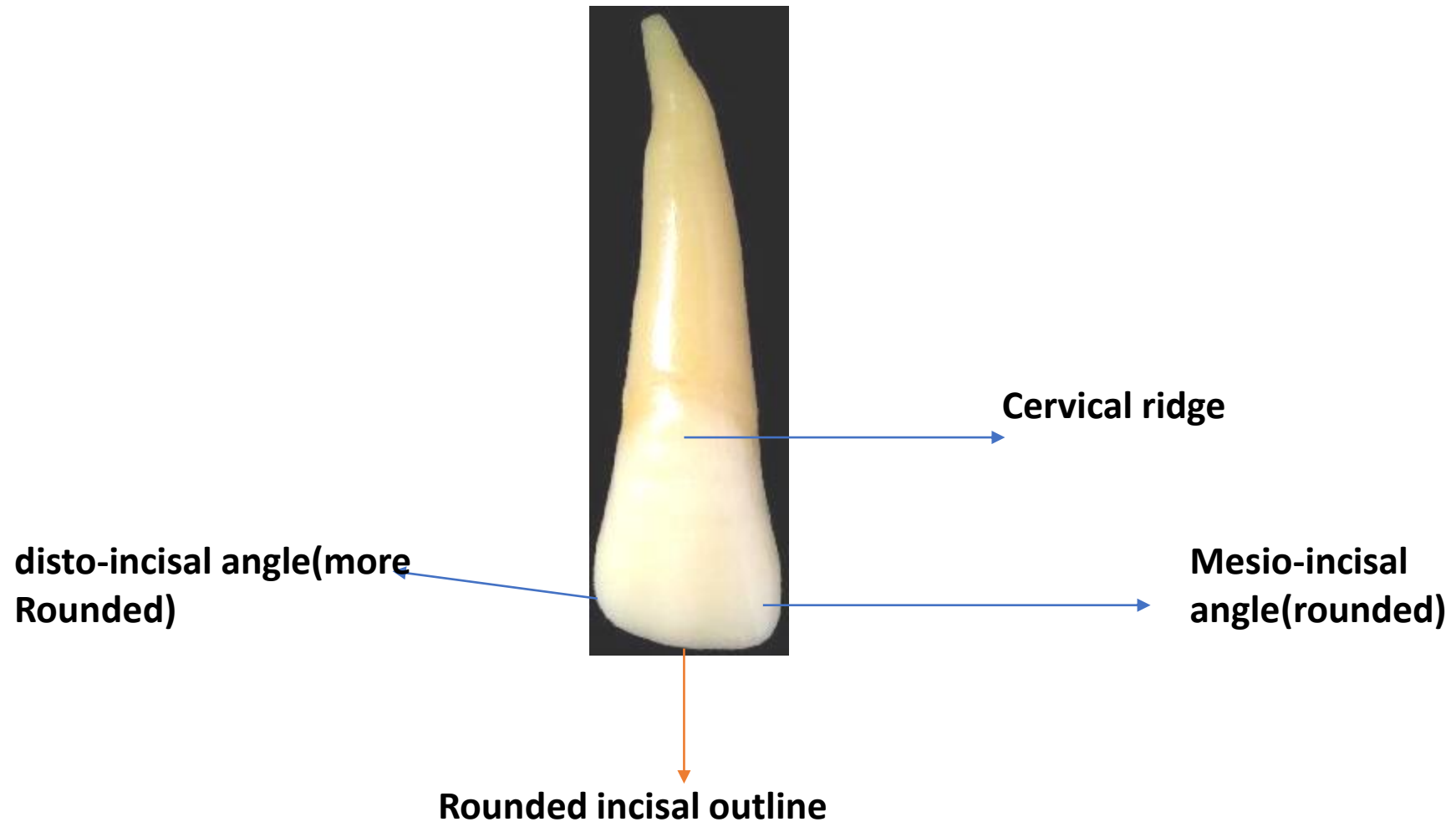

Identify landmarks



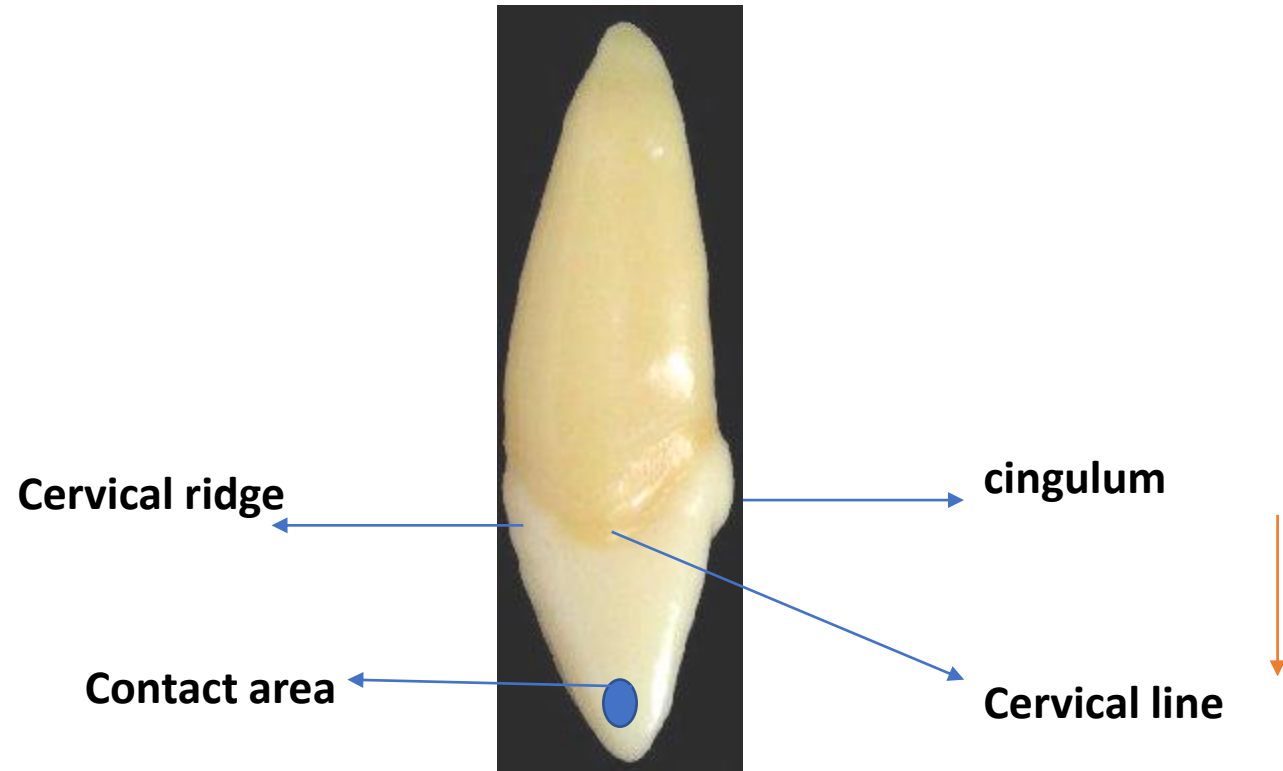

Lingual aspect of upper lateral incisor



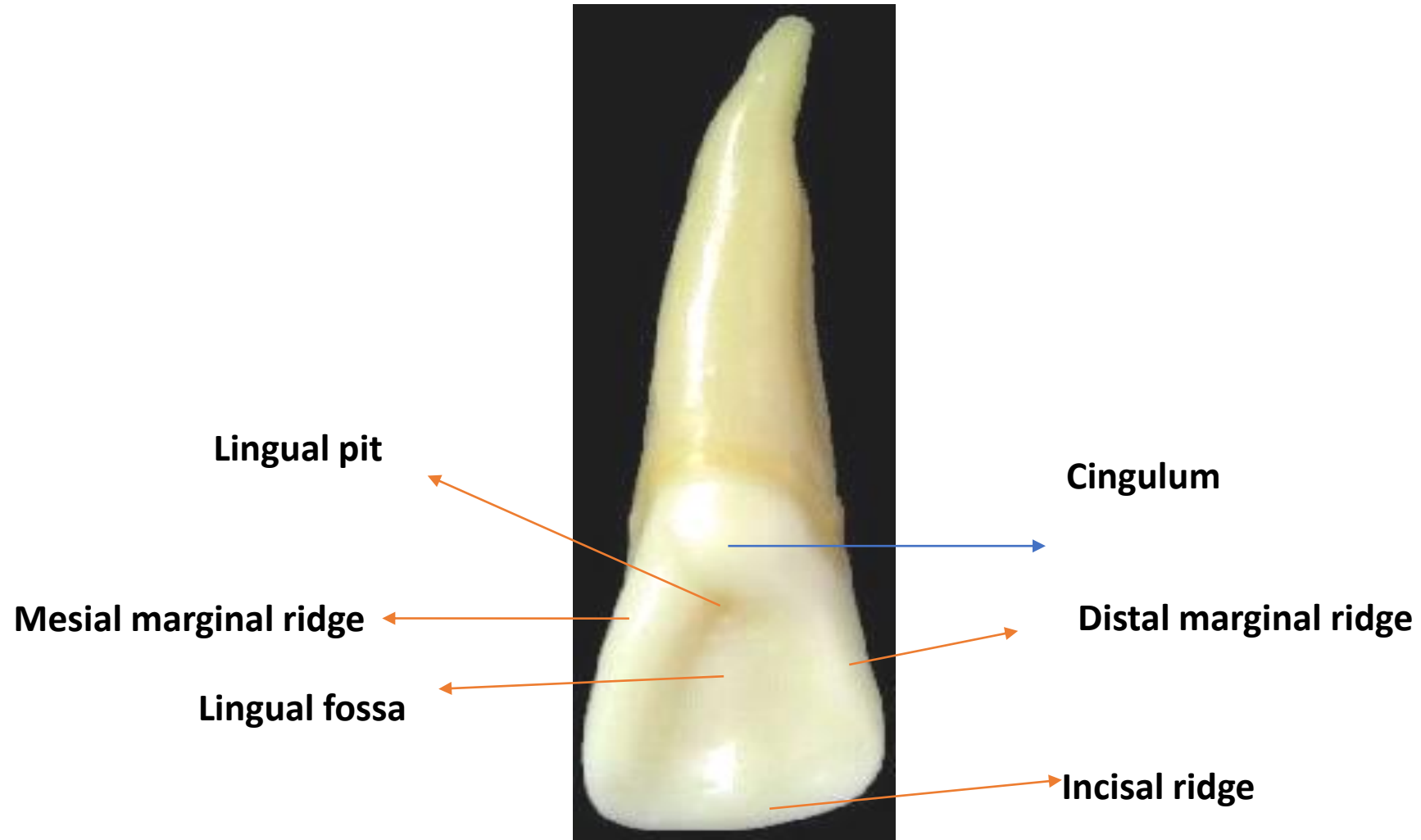

Incisal aspect of upper lateral incisor



Labial aspect of lower central incisor



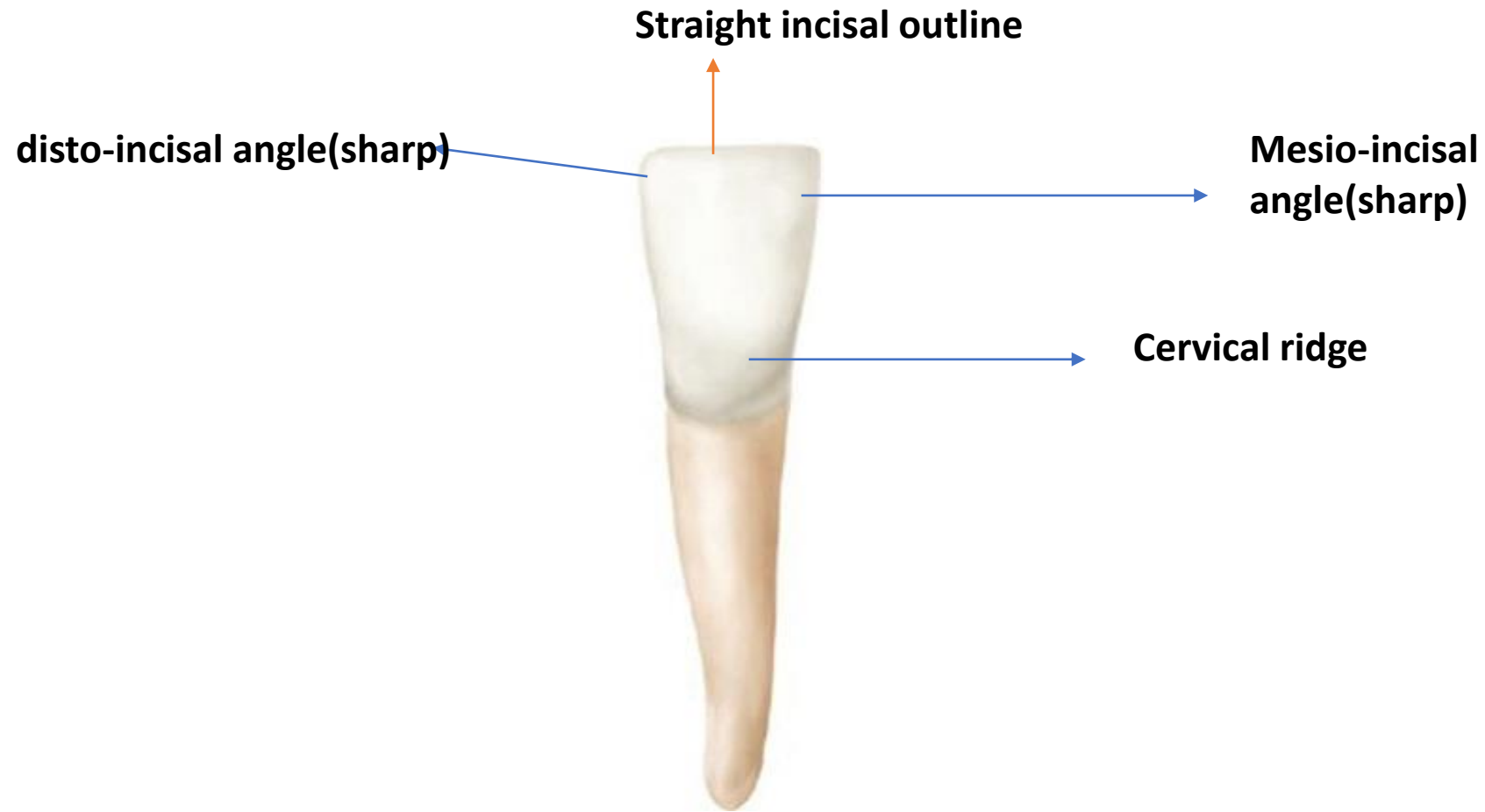

Lingual aspect of lower central incisor



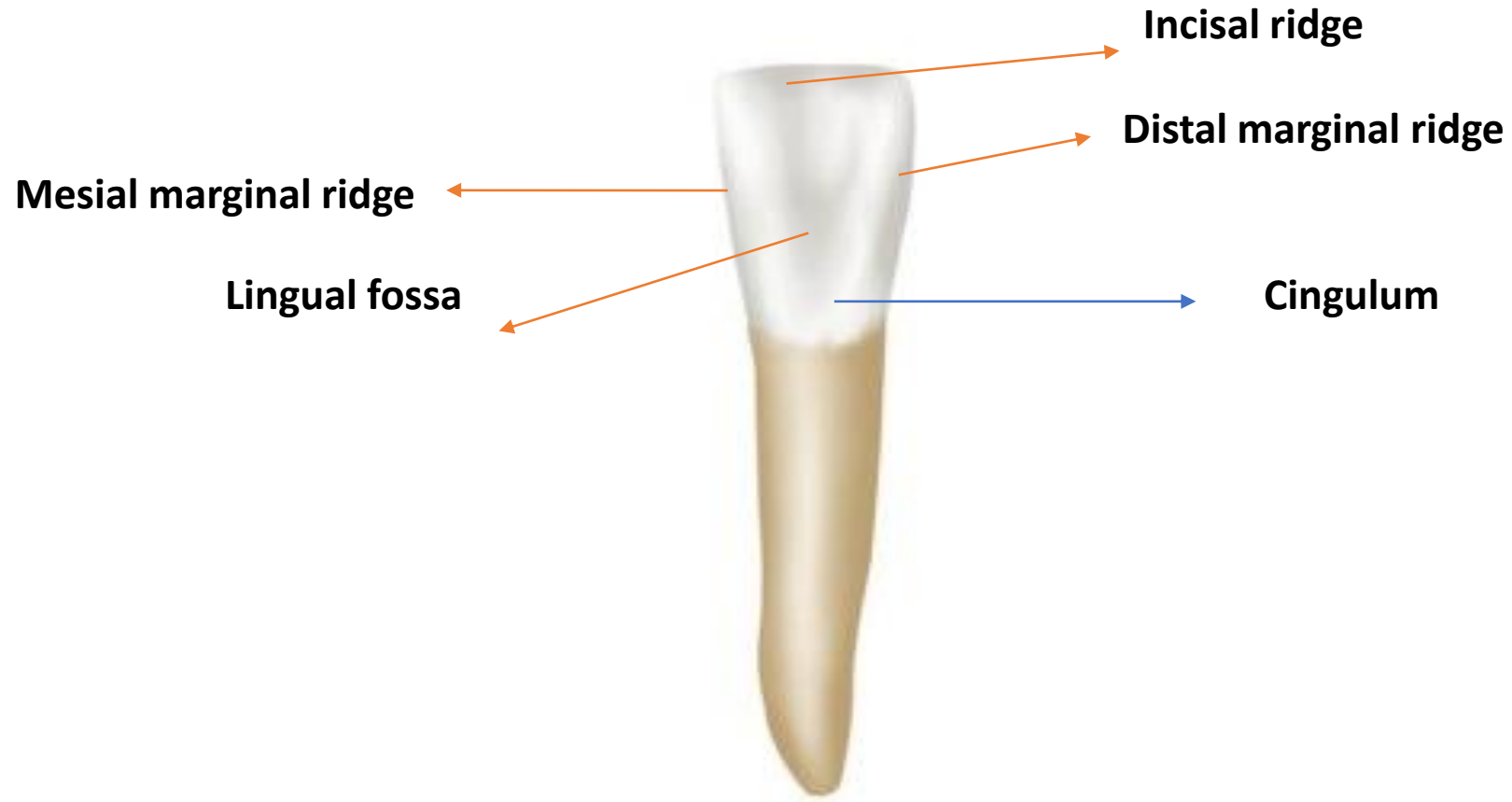

Incisal aspect of lower central incisor



Labial aspect of lower lateral incisor



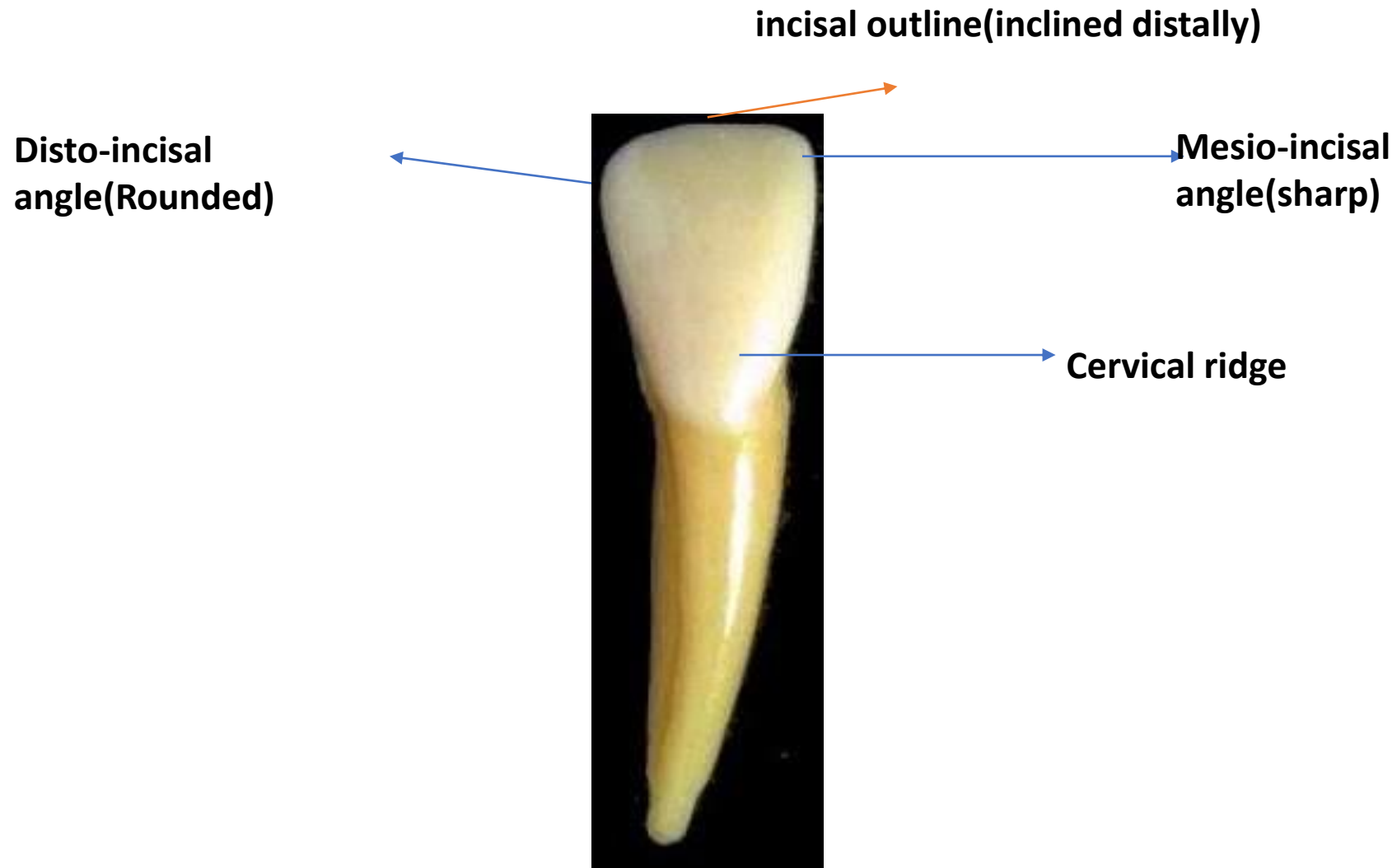

Lingual aspect of lower lateral incisor



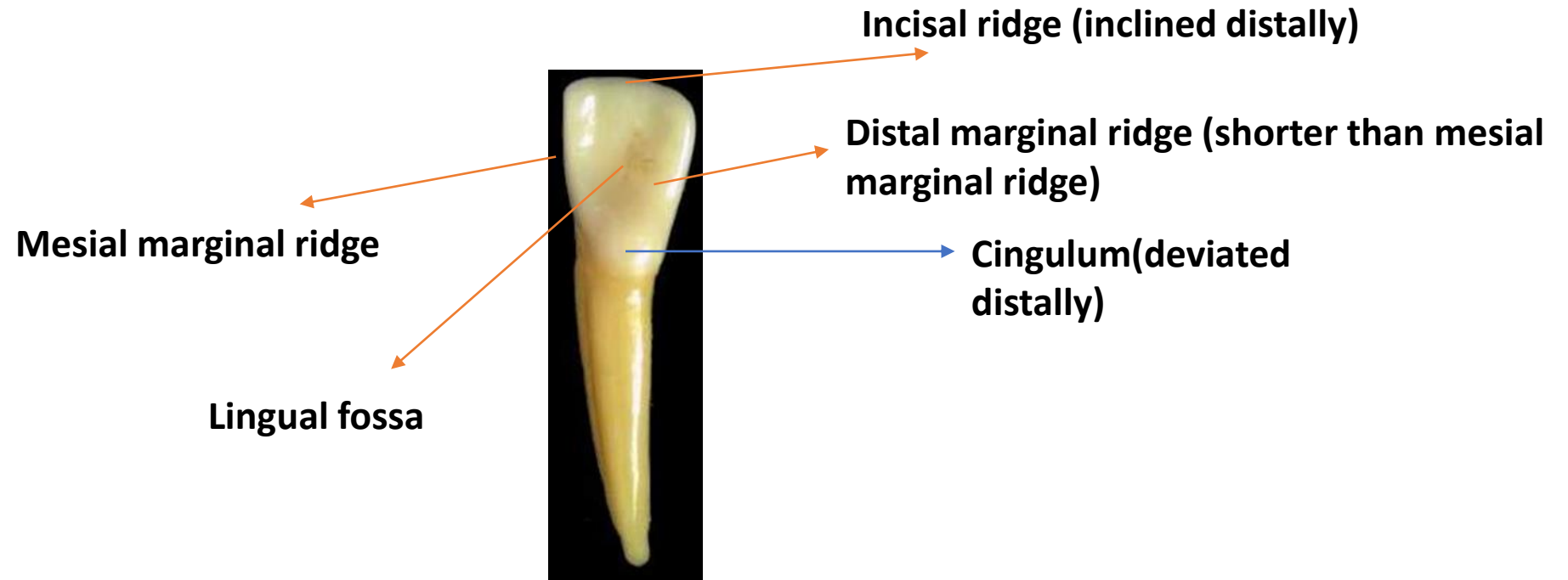

Incisal aspect of lower lateral incisor



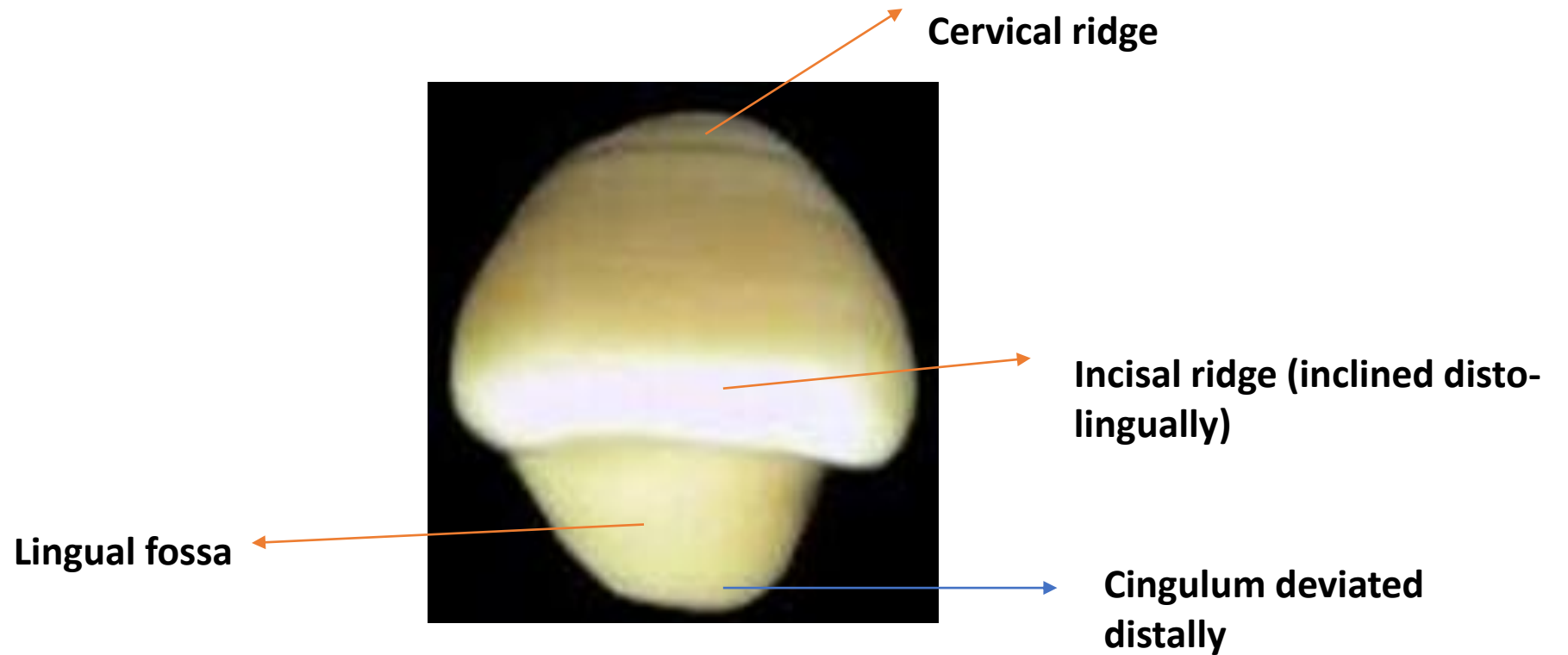

Labial aspect of upper canine



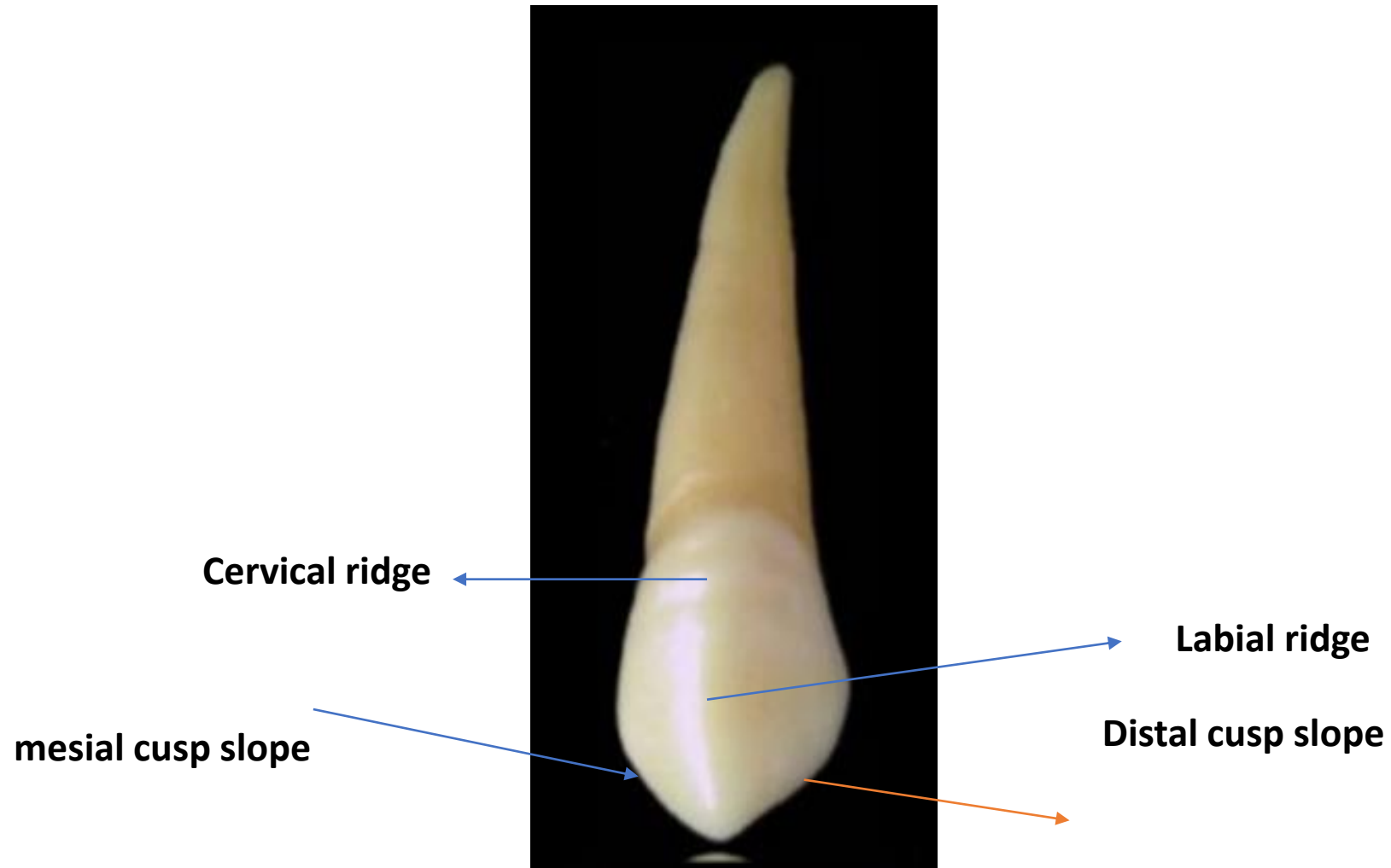

lingual aspect of upper canine



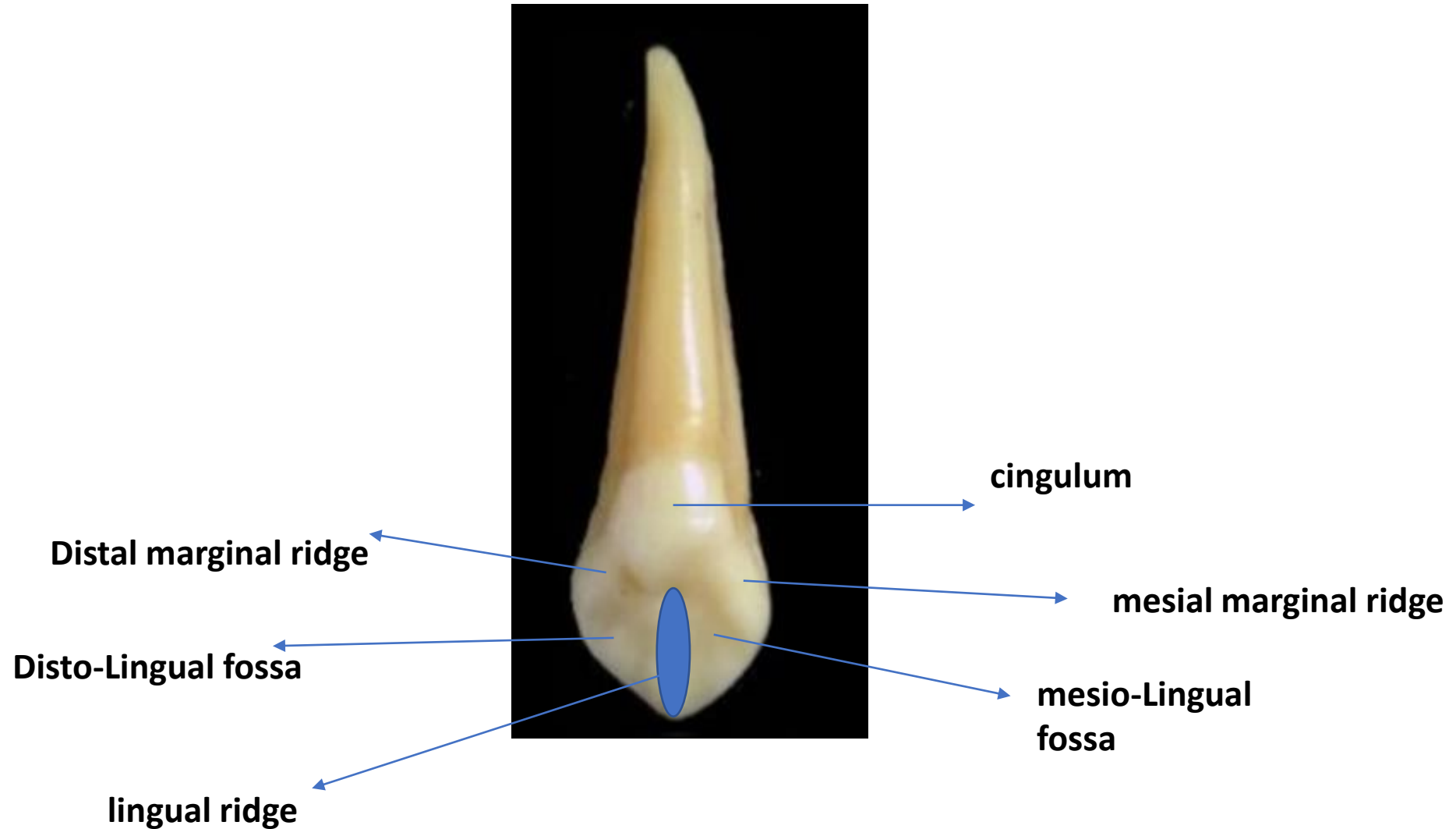

Incisal aspect of upper canine



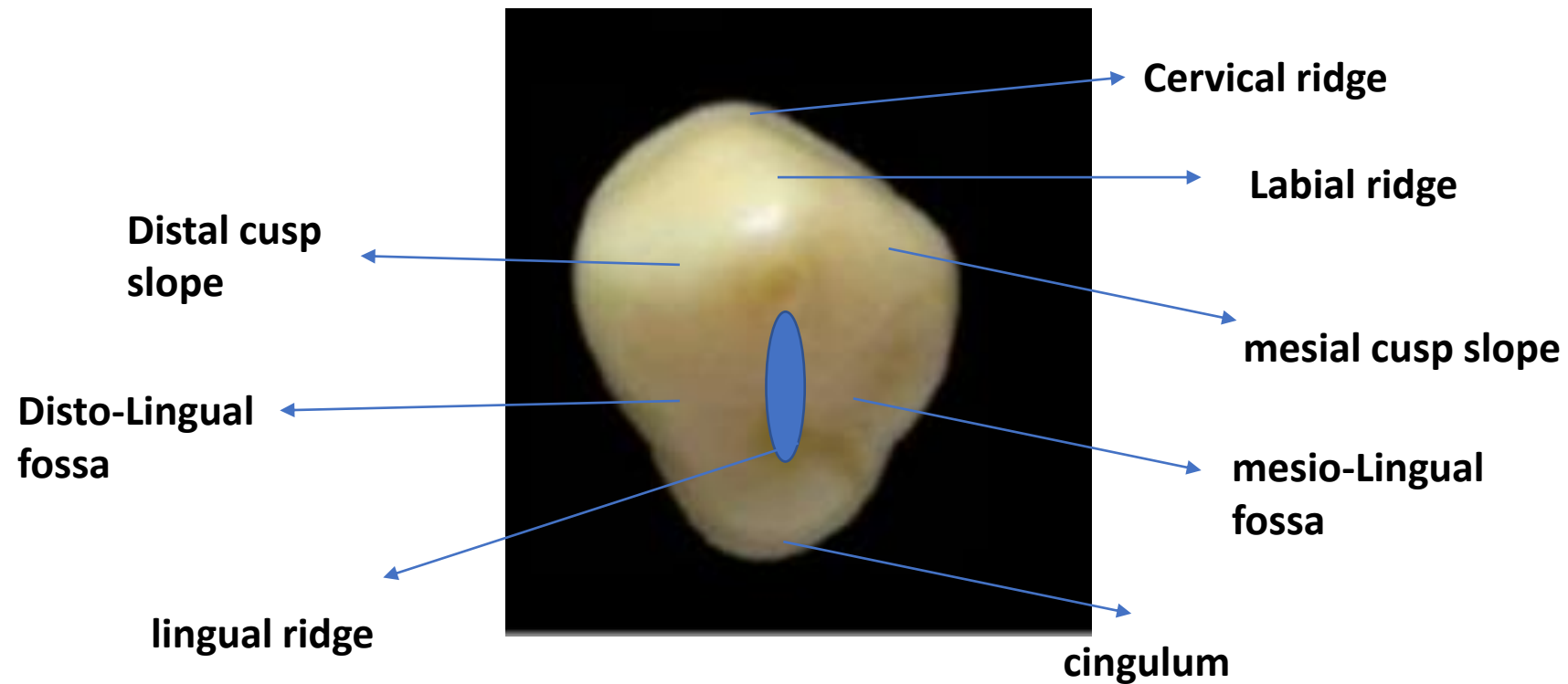

Labial aspect of lower canine



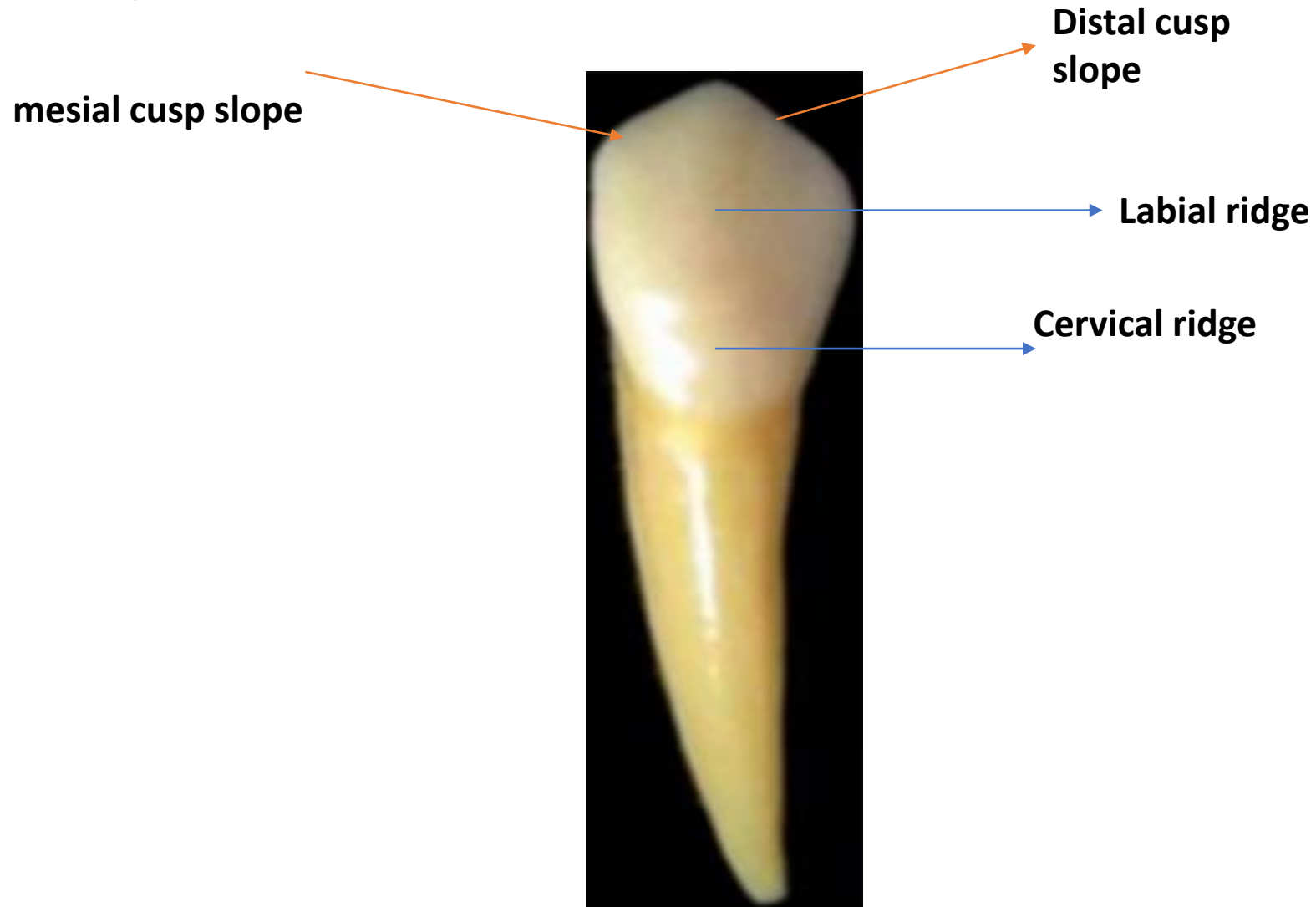

Lingual aspect of lower canine



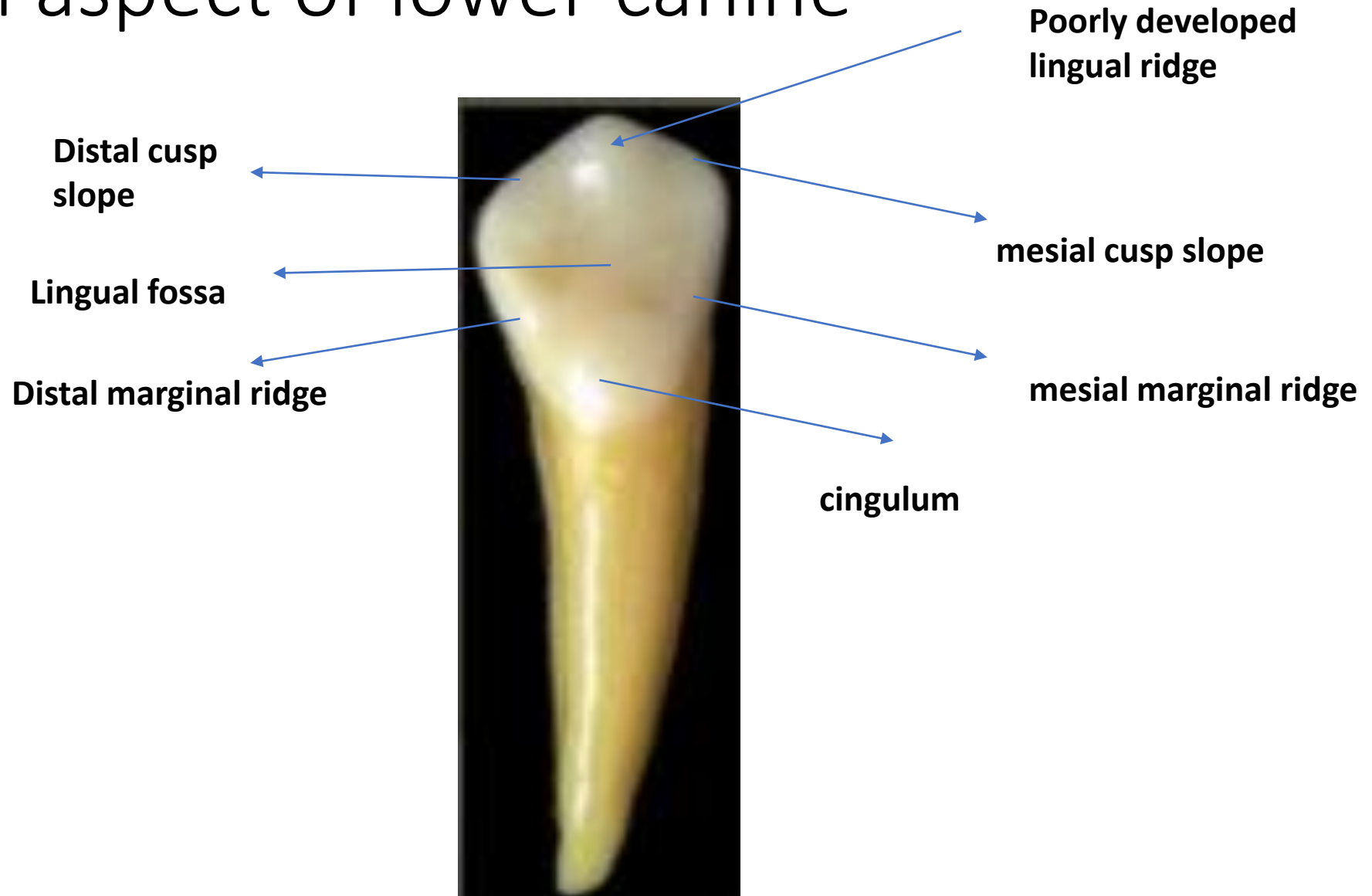

Incisal aspect of lower canine

